Fig 1. Establishment of burn wound infection by subcutaneous and topical administration of *Pseudomonas aeruginosa*.



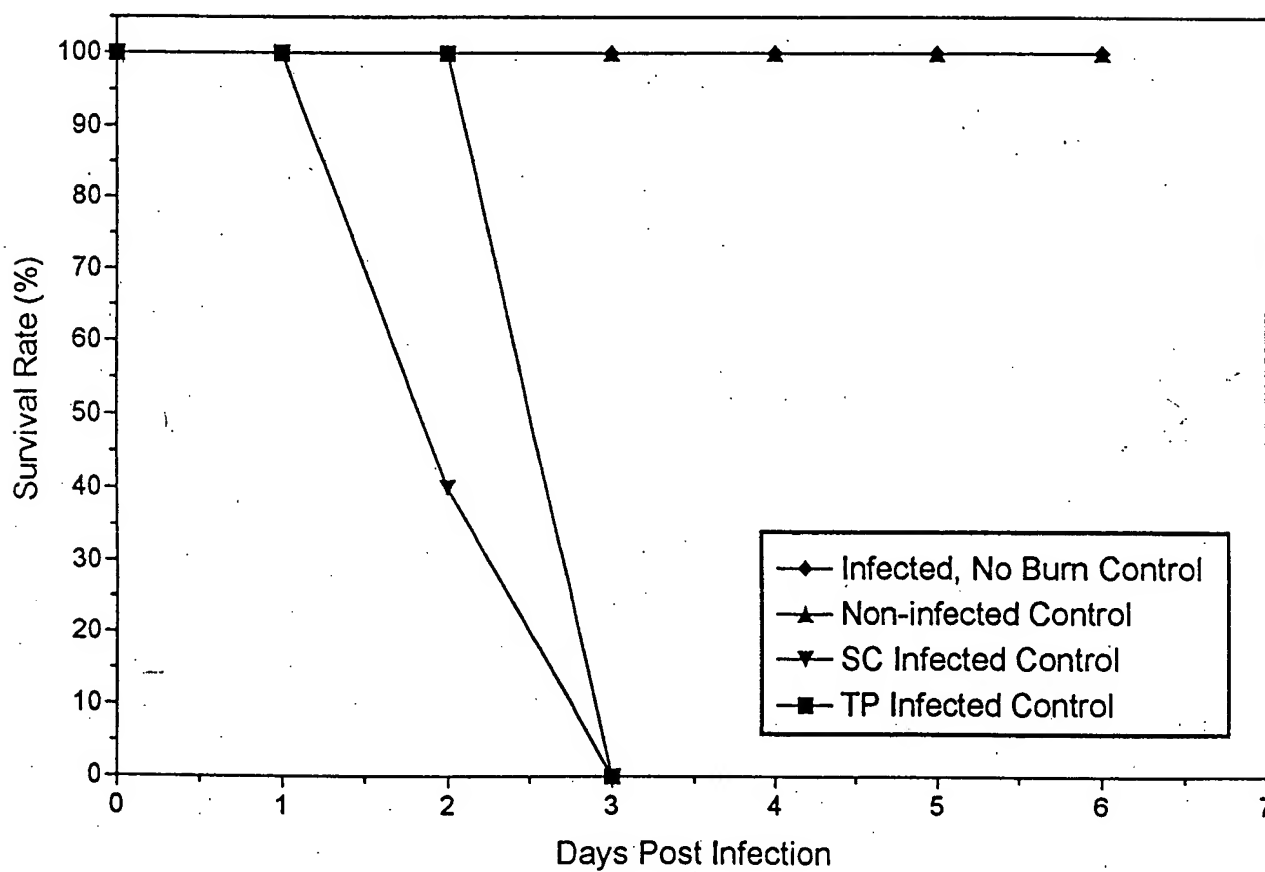

**Fig 2.** Optimization of routes of nubiotic administration for the treatment of burn wound infection.

